Muscle

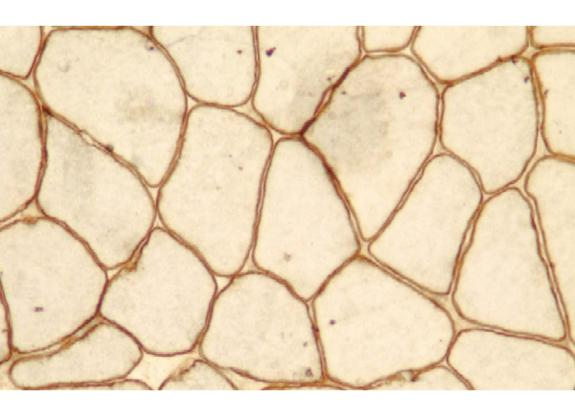

Normal muscle, dystrophin immunohistochemistry, on frozen section. Sample of normal muscle stained with an antibody to dystrophin shows the normal subsarcolemmal localization of this protein demonstrated by the linear peripheral brown staining of every myofiber.